


In Focus

- 201 **Spotlight on the January 30 issue**
- 202 **This Week's *Neurology*® Podcast**

Editorials

- 203 **Informed consent in acute ischemic stroke: It's on us**
J.J. Majersik and L.B. Morgenstern
- 205 **Caffeine and Parkinson disease: A possible diagnostic and pathogenic breakthrough**
D.G. Munoz and S. Fujitaka
- 207 **Non-EEG seizure detection is here**
G.L. Krauss and P. Ryvlin

Ⓜ Ahead of Print Articles and Editorials
NPub.org/aheadofprint
In Memoriam

- 209 **William M. Landau, MD (1924–2017)**
J.S. Perlmutter

Articles: Short Format

 Full articles at Neurology.org/N

- 211 **Racial disparities in refusal of stroke thrombolysis in Chicago**
S.J. Mendelson, N.T. Aggarwal, C. Richards, K. O'Neill, J.L. Holl, and S. Prabhakaran
Ⓜ Editorial, p. 203 Ⓜ Podcast Ⓜ Patient Page
- 212 **The Pediatric Stroke Outcome Measure: A predictor of outcome following arterial ischemic stroke**
A.N. Cooper, V. Anderson, S. Hears, M. Greenham, R.W. Hunt, M.T. Mackay, P. Monagle, and A.L. Gordon
Ⓜ CME Course
- 213 **Optic nerve head edema among patients presenting to the emergency department**
V. Sachdeva, C. Vasseneix, R. Hage, S. Bidot, L.C. Clough, D.W. Wright, N.J. Newman, V. Biousse, and B.B. Bruce
- 214 **Pathologic Thr¹⁷⁵ tau phosphorylation in CTE and CTE with ALS**
A.J. Moszczynski, W. Strong, K. Xu, A. McKee, A. Brown, and M.J. Strong
Open Access Article
- 215 **Comparing ¹⁸F-AV-1451 with CSF t-tau and p-tau for diagnosis of Alzheimer disease**
N. Mattsson, R. Smith, O. Strandberg, S. Palmqvist, M. Schöll, P.S. Insel, D. Hagerström, T. Ohlsson, H. Zetterberg, K. Blennow, J. Jögi, and O. Hansson
Open Access Article Ⓜ Class of Evidence
- 216 **Comment: Tau CSF proteins for diagnosis but tau PET imaging for AD diagnosis and staging**
M. Otto
- 217 **Asymmetric TDP pathology in primary progressive aphasia with right hemisphere language dominance**
G. Kim, S. Vahedi, T. Gefen, S. Weintraub, E.H. Biglo, M.-M. Mesulam, and C. Geula
- 218 **Serum caffeine and metabolites are reliable biomarkers of early Parkinson disease**
M. Fujimaki, S. Salki, Y. Li, N. Kaga, H. Taka, T. Hatano, K.-I. Ishikawa, Y. Oji, A. Mori, A. Okuzumi, T. Koinuma, S.-I. Ueno, Y. Imamiuchi, T. Ueno, Y. Miura, M. Funayama, and N. Hattori
Ⓜ Editorial, p. 205 Open Access Article Ⓜ Class of Evidence

Continued

219 **Atypical periodic paralysis and myalgia: A novel RYRI phenotype**

E. Matthews, C. Neuwirth, F. Jaffer, R.S. Scalco, D. Fialho, M. Parton, D. Raja Rayan, K. Suetterlin, R. Sud, R. Spiegel, R. Meln, H. Houlden, A. Schaefer, E. Healy, J. Palace, R. Quinlivan, S. Treves, J.L. Holton, H. Jungbluth, and M.G. Hanna

Open Access Article

220 **Effects of physical comorbidities on disability progression in multiple sclerosis**

T. Zhang, H. Tremlett, F. Zhu, E. Kingwell, J.D. Fisk, V. Bhan, T. Campbell, K. Stadnyk, R. Carruthers, C. Wolfson, S. Warren, and R.A. Marrie, for the CIHR Team In the Epidemiology and Impact of Comorbidity on Multiple Sclerosis

221 **Automated real-time detection of tonic-clonic seizures using a wearable EMG device**

S. Beniczky, I. Conradsen, O. Henning, M. Fabricius, and P. Wolf

CME Course Editorial, p. 207 Open Access Article

Class of Evidence

Views & Reviews

222 **Dementia in Latin America: Assessing the present and envisioning the future**

M.A. Parra, S. Baez, R. Allegri, R. Nitrini, F. Lopera, A. Slachevsky, N. Custodio, D. Lira, O. Piguet, F. Kumfor, D. Huepe, P. Cogram, T. Bak, F. Manes, and A. Ibanez

Open Access

Clinical/Scientific Notes

232 **COL4A1 and fetal vascular origins of schizencephaly**

R. Khalid, P. Krishnan, K. Andres, S. Blaser, S. Miller, M. Moharir, and N. Dlamini

Reflections: Neurology and the Humanities

235 **Tremors**

A. Budhram

Audio

NeuroImages

237 **Hemorrhagic intraspinal paragonimiasis**

M. Wang, Y. Ju, X. Liu, L. Lv, Z. Wang, and S. Jiang

Resident & Fellow Section

239 **Resident & Fellow Rounds**

J.J. Millichap and R.E. Strowd III

242 **Mystery Case: A 48-year-old woman with bizarre behavior, neurologic symptoms, and progressive decline**

N.K. Kesari, T. Fleet, B. Alenzi, and J.C. Goodman

e435 **Clinical Reasoning: A 66-year-old woman with seizures and progressive right-sided weakness**

B.D. St-Pierre, A.-M. Trudelle, and R.J. Laforce

e440 **Teaching NeuroImages: Congenital membrane causing unilateral hydrocephalus**

V. Sivakumar and V. Indiran

e442 **Teaching NeuroImages: Atrophy in epileptic encephalopathy**

I. Helbig and L. Adang

Patient Page

e444 **Black patients missing out on stroke treatment**

A. Saadi

Disputes & Debates: Editors' Choice

248 **Editors' note: Teaching NeuroImages: Amlodipine-responsive trigeminal neuralgia: An alibi for vascular compression theory**

C. Karam and R.C. Griggs

248 **Reader response: Teaching NeuroImages: Amlodipine-responsive trigeminal neuralgia: An alibi for vascular compression theory**

G. Lanzino and E. Giordan

249 **Author response: Teaching NeuroImages: Amlodipine-responsive trigeminal neuralgia: An alibi for vascular compression theory**

R. Uniyal, V.K. Paliwal, H.S. Malhotra, R.K. Garg, and N. Kumar

249 **Editors' note: Burnout, career satisfaction, and well-being among US neurology residents and fellows in 2016**

C. Karam and R.C. Griggs

250 **Reader response: Burnout, career satisfaction, and well-being among US neurology residents and fellows in 2016**

N.K. Sethi

250 **Author response: Burnout, career satisfaction, and well-being among US neurology residents and fellows in 2016**

K.H. Levin, T.D. Shanafelt, C.M. Keran, N.A. Busis, L.A. Foster, J.R.V. Molano, C.A. O'Donovan, J.B. Ratliff, H.B. Schwarz, J.A. Sloan, and T.L. Cascino

Department

In the Next Issue of Neurology*



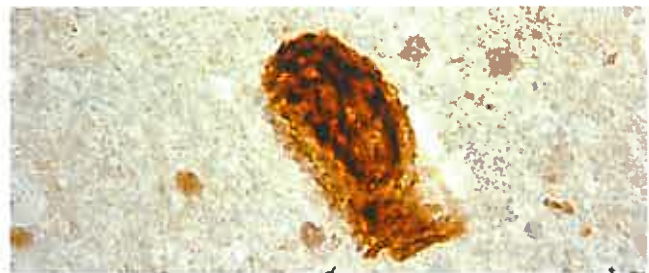

Cover image

Tau pathology in hippocampus and ventral horn in CTE and CTE-ALS. See page 214