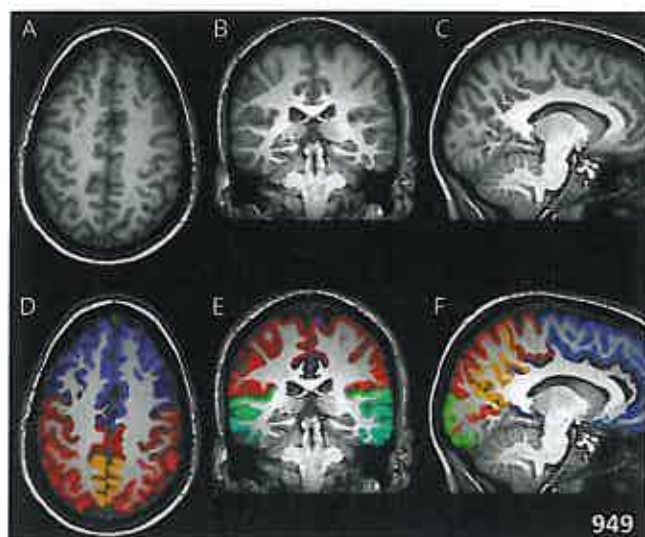
949



954



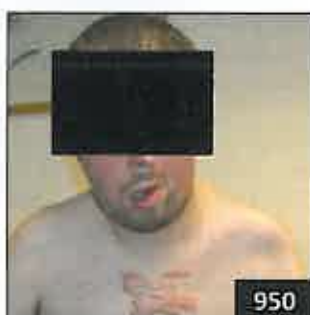

950

Select figures listed on the Table of Contents only appear within the full-length articles online.

In Focus

- 943 Spotlight on the May 22 issue
- 944 This Week's *Neurology*® Podcast

Editorials

- 945 **Anatomo-functional basis of restless legs syndrome**
T. Mano and R.J. Thomas
- 947 **Time to separate MOG-Ab-associated disease from AQP4-Ab-positive neuromyelitis optica spectrum disorder**
Y. Hachohen and J. Palace

Articles: Short Format

Full articles at Neurology.org/N

- 949 **Involvement of the central somatosensory system in restless legs syndrome: A neuroimaging study**
B.-Y. Lee, J. Kim, J.R. Connor, G.D. Podskalny, Y. Ryu, and Q.X. Yang
CME Course Editorial, p. 945
- 950 **Multifocal demyelinating motor neuropathy and hamartoma syndrome associated with a de novo *PTEN* mutation**
B. Bansagi, V. Phan, M.R. Baker, J. O'Sullivan, M.J. Jennings, R.G. Whittaker, J.S. Müller, J. Duff, H. Griffin, J.A.L. Miller, G.S. Gorman, H. Lochmüller, P.F. Chinnery, A. Roos, L.E. Swan, and R. Horvath
Open Access Article
- 951 **Effectiveness of opicapone and switching from entacapone in fluctuating Parkinson disease**
J.J. Ferreira, A.J. Lees, W. Poewe, O. Rascol, J.-F. Rocha, B. Keller, and P. Soares-da-Silva
Class of Evidence
- 952 **Clinical spectrum and prognostic value of CNS MOG autoimmunity in adults: The MOGADOR study**
A. Cobo-Calvo, A. Ruiz, E. Mallart, B. Audoin, H. Zephir, B. Bourre, J. Ciron, N. Collongues, D. Brassat, F. Cotton, C. Papet, F. Durand-Dubief, and D. Laplaud, On behalf of the OFSEP and NOMADMUS Study Group
Editorial, p. 947
- 953 **Neutrophil counts, neutrophil ratio, and new stroke in minor ischemic stroke or TIA**
B. Zhu, Y. Pan, J. Jing, X. Meng, X. Zhao, L. Liu, D. Wang, S.C. Johnston, H. Li, Y. Wang, Z. Wang, and Y. Wang, On behalf of the CHANCE Investigators
- 954 **Identification of a specific functional network altered in poststroke cognitive impairment**
C. Bournonville, H. Hénon, T. Dondaine, C. Delmaire, S. Bombols, A.-M. Mendyk, C. Cordonnier, S. Moulin, X. Leclerc, R. Bordet, and R. Lopes
- 955 **ABBY: A phase 2 randomized trial of crenezumab in mild to moderate Alzheimer disease**
J.L. Cummings, S. Cohen, C.H. van Dyck, M. Brody, C. Curtis, W. Cho, M. Ward, M. Friesenhahn, C. Rabe, F. Brunstein, A. Quartino, L.A. Honigberg, R.N. Fujl, D. Clayton, D. Mortensen, C. Ho, and R. Paul
CME Course Open Access Article Podcast
Class of Evidence

Ahead of Print Articles and Editorials

Neurology.org/ahheadofprint

Continued

956 **Longitudinal decline in structural networks predicts dementia in cerebral small vessel disease**

A.J. Lawrence, E.A. Zeestraten, P. Benjamin, C.P. Lambert, R.G. Morris, T.R. Barrick, and H.S. Markus

Open Access Article

957 **Brain pathology is related to total daily physical activity in older adults**

A.S. Buchman, R.J. Dawe, L. Yu, A. Lim, R.S. Wilson, J.A. Schneider, and D.A. Bennett

958 **Amyloid deposition and brain structure as long-term predictors of MCI, dementia, and mortality**

O.L. Lopez, J.T. Becker, Y.F. Chang, W.E. Klunk, C. Mathis, J. Price, H.J. Aizenstein, B. Snitz, A.D. Cohen, S.T. DeKosky, M. Ikonomic, M.I. Kamboh, and L.H. Kuller

What's Happening

959 **What's happening in *Neurology****

960 **What's happening in *Neurology** Clinical Practice**

961 **What's happening in *Neurology** Genetics**

962 **What's happening in *Neurology** Neuroimmunology & Neuroinflammation**

963 **What's happening in *Without Borders***

Views & Reviews

964 **Preapproval and postapproval evidence on drugs for multiple sclerosis**

C. Gerardi, V. Bertele, S. Rossi, S. Garattini, and R. Banzl

Clinical/Scientific Notes

974 **Transient swelling in the globus pallidus and substantia nigra in childhood suggests SENDA/BPAN**

A. Ishiyama, Y. Kimura, A. Iida, Y. Saito, Y. Miyamoto, M. Okada, N. Sato, I. Nishino, and M. Sasaki

Reflections: Neurology and the Humanities

977 **In search of a there there**

S.C. LaHue

Audio

NeuroImages

979 **Nondecussating retinal-fugal fiber syndrome (achiasmatic syndrome)**

R. Nikam, V. Kandula, and A. Donuru

Resident & Fellow Section

981 **Opinion and Special Articles: Stress when performing the first lumbar puncture may compromise patient safety**

M.J.V. Henriksen, T. Wienecke, J. Kristiansen, Y.S. Park, C. Ringsted, and L. Konge

e1929 **Pearls & Oysters: An unusual neuropsychiatric manifestation of systemic lupus erythematosus**

D.D. Kim, C. Ho, R. Kling, and S.A. Morrow

e1933 **Teaching NeuroImages: Convexal subarachnoid hemorrhage accompanied by transient global amnesia**

M. Beitzke, C. Enzinger, and F. Fazekas

e1935 **Teaching NeuroImages: Spontaneous regression of AVM feeding pedicle pseudoaneurysms**

E. Giordan, L. Rinaldo, and G. Lanzino

Disputes & Debates: Editors' Choice

988 **Editors' note: Blood pressure reduction and noncontrast CT markers of intracerebral hemorrhage expansion**

C. Karam and S. Galetta

988 **Reader response: Blood pressure reduction and noncontrast CT markers of intracerebral hemorrhage expansion**

Z. Ye, J. Zheng, and C. You

989 **Author response: Blood pressure reduction and noncontrast CT markers of intracerebral hemorrhage expansion**

A. Morotti, J. Rosand, and J.N. Goldstein

989 **Editors' note: Anti-cytosolic 5'-nucleotidase 1A (cN1A) autoantibodies in motor neuron diseases**

C. Karam and S. Galetta

990 **Reader response: Anti-cytosolic 5'-nucleotidase 1A (cN1A) autoantibodies in motor neuron diseases**

A. Budhram

990 **Author response: Anti-cytosolic 5'-nucleotidase 1A (cN1A) autoantibodies in motor neuron diseases**

T. Llewellyn

Department

In the Next Issue of *Neurology**



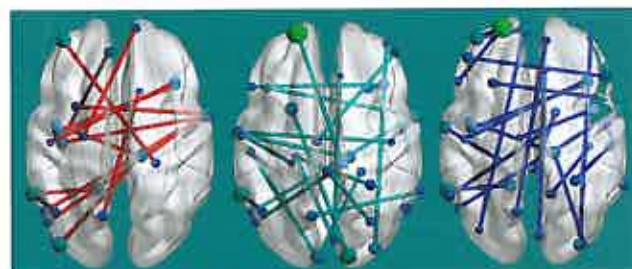

Cover image

Detail of glass brain showing correlation between the functional network and cognitive domains in a patient with poststroke cognitive impairment. Attention (red), language (cyan), and executive (blue).

See page 954