

Select figures listed on the Table of Contents only appear within the full-length articles online.

### In Focus

- 853 **Spotlight on the November 6 issue**
- 854 **This Week's *Neurology*® Podcast**

### Special Editorial







- 855 **Preprints and the implications for subsequent peer review and publishing**  
R.A. Gross

### Editorial

- 857 **Reduced risk of dementia among patients with atrial fibrillation receiving oral anticoagulants**  
L.A. Sposato and L.Y. Chen

### Articles: Short Format

Full articles at [Neurology.org/N](http://Neurology.org/N)

- 859 **Atrial fibrillation, antithrombotic treatment, and cognitive aging: A population-based study**  
M. Ding, L. Fratiglioni, K. Johnell, G. Santoni, J. Fastbom, P. Ljungman, A. Marengoni, and C. Qiu  
Open Access Article  Editorial, p. 857
- 860 **Racial differences in recurrent ischemic stroke risk and recurrent stroke case fatality**  
K. C. Albright, L. Huang, J. Blackburn, G. Howard, M. Mullen, V. Bittner, P. Muntner, and V. Howard
- 861 **Outcomes after ischemic stroke caused by intracranial atherosclerosis vs dissection**  
J. Shin, J.-W. Chung, M.S. Park, H. Lee, J. Cha, W.-K. Seo, G.-M. Kim, and O.Y. Bang
- 862 **Middle cerebral artery geometric features are associated with plaque distribution and stroke**  
Y.-N. Yu, M.-L. Li, Y.-Y. Xu, Y. Meng, H. Trieu, J.P. Villablanca, S. Gao, F. Feng, D.S. Liebeskind, and W.-H. Xu
- 863 **Congenital myasthenic syndromes in adult neurology clinic: A long road to diagnosis and therapy**  
J.C. Kao, M. Milone, D. Selcen, X.-M. Shen, A.G. Engel, and T. Llewellyn
- 864 **Use of newer disease-modifying therapies in pediatric multiple sclerosis in the US**  
K.M. Krysko, J. Graves, M. Rensel, B. Weinstock-Guttman, G. Aaen, L. Benson, T. Chitnis, M. Gorman, M. Goyal, L. Krupp, T. Lotze, S. Mar, M. Rodriguez, J. Rose, M. Waltz, T.C. Casper, and E. Waubant, on behalf of the US Network of Pediatric MS Centers  
 CME Course  Podcast
- 865 **Risk factors of hippocampal sclerosis in the oldest old: The 90+ Study**  
T. Trieu, S.A. Sajjadi, C.H. Kawas, P.T. Nelson, and M.M. Corrada
- 866 **Golgin A4 in CSF and granulovacuolar degenerations of patients with Alzheimer disease**  
F. Kork, J. Jankowski, A. Goswami, J. Weis, G. Brook, A. Yamoah, J. Anlnk, E. Aronica, S. Fritz, C. Huck, C. Schipke, O. Peters, M. Tepel, H. Noels, and V. Jankowski  
 Class of Evidence
- 867 **Regional amyloid accumulation and cognitive decline in initially amyloid-negative adults**  
M.E. Farrell, X. Chen, M.M. Rundle, M.Y. Chan, G.S. Wlg, and D.C. Park  
 CME Course  Open Access Article

### Ahead of Print Articles and Editorials

[NPub.org/aheadofprint](http://NPub.org/aheadofprint)

Continued

- 868 **Generalized polyspike train: An EEG biomarker of drug-resistant idiopathic generalized epilepsy**  
Y. Sun, U. Seneviratne, P. Perucca, Z. Chen, M.K. Tan, T.J. O'Brien, W. D'Souza, and P. Kwan

### What's Happening

- 869 **What's happening in *Neurology*\***
- 870 **What's happening in Innovations in Care Delivery**

### Views & Reviews

- 871 **Clinical correlates of quantitative EEG in Parkinson disease: A systematic review**  
V.J. Geraedts, L.I. Boon, J. Marinus, A.A. Gouw, J.J. van Hilten, C.J. Stam, M.R. Tannemaat, and M.F. Contarino

### Clinical/Scientific Notes

- 884 **Neuronal intranuclear inclusion disease showing intranuclear inclusions in renal biopsy 12 years earlier**  
M. Motoki, H. Nakajima, T. Sato, M. Tada, A. Kakita, and S. Arawaka

### Reflections: Neurology and the Humanities

- 887 **Four poems**  
E.R. Wolpov  
🎧 Audio

### NeuroImages

- 889 **Intrasellar herniation: A newly described variant of downward central herniation**  
F.T. Pacheco, K. Nael, and P.S. Pawha

### Resident & Fellow Section

- 891 **Clinical Reasoning: A 22-year-old man presenting with headache and right leg jerks**  
A.J. Schupper, K. McGehrin, J. Ravits, and D. Lee  
🎥 Video
- e1831 **Pearls & Oysters: Windmill nystagmus in paraneoplastic cerebellar degeneration**  
S.-U. Lee, H.-J. Kim, S.-W. Oh, E.Y. Song, J.-Y. Choi, and J.-S. Kim  
🎥 Video
- e1834 **Teaching NeuroImages: Morphology of lumbosacral dorsal root ganglia and plexus in hereditary transthyretin amyloidosis**  
T. Masuda, M. Ueda, M. Kitajima, K. Morita, Y. Misumi, T. Yamashita, K. Obayashi, Y. Yamashita, and Y. Ando
- e1836 **Teaching Video NeuroImages: Ictal vomiting in a child**  
G. Aungaroon and M. Vawter-Lee  
🎥 Video

### Disputes & Debates: Editors' Choice

- 896 **Editors' note: Teaching Video NeuroImages: Pulsatile proptosis and wall-eyed bilateral internuclear ophthalmoplegia**  
C. Karam and S. Galetta
- 896 **Reader response: Teaching Video NeuroImages: Pulsatile proptosis and wall-eyed bilateral internuclear ophthalmoplegia**  
T.-K. Lee, E.-S. Lee, S.-H. Lee, and J.-S. Kim
- 897 **Author response: Teaching Video NeuroImages: Pulsatile proptosis and wall-eyed bilateral internuclear ophthalmoplegia**  
E. Papageorgiou, E.E. Tslroni, S. Androudi, and P. Koltsidopoulos
- 898 **Editors' note: Usefulness of ADAMTS13 to predict response to recanalization therapies in acute ischemic stroke**  
C. Karam and S. Galetta
- 898 **Reader response: Usefulness of ADAMTS13 to predict response to recanalization therapies in acute ischemic stroke**  
M. Gavrilaki, I. Sakellari, and V. Kimiskidis
- 899 **Author response: Usefulness of ADAMTS13 to predict response to recanalization therapies in acute ischemic stroke**  
A. Bustamante and J. Montaner

### Correction

- 900 **Teaching Video NeuroImages: Pulsatile proptosis and wall-eyed bilateral internuclear ophthalmoplegia**

### Department

#### In the Next Issue of *Neurology*\*



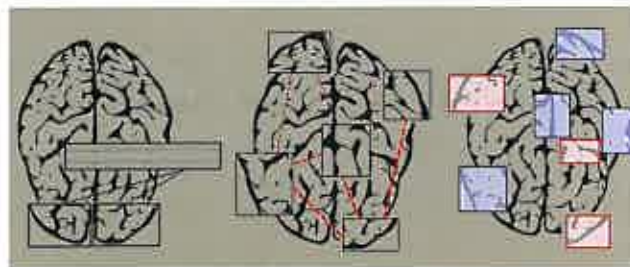

#### 🎥 Cover image

Principles of quantitative EEG analyses in a patient with Parkinson disease: spectral, connectivity, and network. Colorized by Cindy Abair, *Neurology* Senior Graphics Editor.  
See page 871