

Neurology[®]

Table of Contents

Volume 86, Number 17, April 26, 2016

Neurology.org

THE MOST WIDELY READ AND HIGHLY CITED PEER-REVIEWED
NEUROLOGY JOURNAL



IN FOCUS

- 1565 Spotlight on the April 26 Issue
1642 This Week's Neurology[®] Podcast

EDITORIALS

- 1566 Drawing on the right brain for aphasia recovery
A.M. Barrett and R.H. Hamilton
- 1568 Management of patients with transient ischemic attack in the emergency department
B. Silver and O. Adeoye
- 1570 Statins and poststroke intracerebral hemorrhage: Concern but increasing reassurance
L.B. Goldstein and P.J. Nederkoorn
- 1572 The place of generic modified-release formulations for epilepsy: Slow and steady
J.A. French and M.J. Berg

ARTICLES

- 1574 Right hemisphere structures predict poststroke speech fluency
E. Pani, X. Zheng, J. Wang, A. Norton, and G. Schlaug
Editorial, p. 1586
- 1582 Association between hospitalization and care after transient ischemic attack or minor stroke
M.K. Kapral, R. Hall, J. Fang, P.C. Austin, F.L. Silver, D.J. Gladstone, L.K. Casaubon, M. Stampelcoski, and J.V. Tu
Editorial, p. 1588
- 1590 Statins and risk of poststroke hemorrhagic complications
J.F. Scheitz, R.L. MacIsaac, A.H. Abdul-Rahim, B. Siegerink, P.M. Bath, M. Endres, K.R. Lees, and C.H. Nolte, on behalf of the VISTA collaboration
Editorial, p. 1570
- 1597 Assessing bioequivalence of generic modified-release antiepileptic drugs
E.L. Johnson, Y.-T. Chang, B. Davit, B.E. Gidal, and G.L. Krauss
Editorial, p. 1572

- 1605 A targeted resequencing gene panel for focal epilepsy
M.S. Hildebrand, C.T. Myers, G.L. Carvill, B.M. Regan, J.A. Damiano, S.A. Mullen, M.R. Newton, U. Nair, E.V. Gazina, C.J. Milligan, C.A. Reid, S. Petrou, I.E. Scheffer, S.F. Berkovic, and H.C. Mefford
- 1613 Obesity and overweight as CAE comorbidities and differential drug response modifiers
R. Arya, C.W. Gillespie, A. Cnaan, M. Devarajan, P. Clark, S. Shinnar, A.A. Vinks, K. Mizuno, and T.A. Glauser, for the Childhood Absence Epilepsy Study Group
- 1622 Diffuse hypomyelination is not obligate for POLR3-related disorders
R. La Piana, F.K. Cayami, L.T. Tran, K. Guerrero, R. van Spaendonk, K. Öunap, S. Pajusalu, T. Haack, E. Wassmer, D. Timmann, H. Mierzewska, B.T. Poll-Thé, C. Patel, H. Cox, T. Atik, H. Onay, F. Ozkinay, A. Vanderver, M.S. van der Knaap, N.I. Wolf, and G. Bernard
- 1627 Validity and feasibility of the EMG direct observation tool (EMG-DOT)
A.N. Leep Hunderfund, D.I. Rubin, R.S. Laughlin, E.J. Sorenson, J.C. Watson, L.K. Jones, D. Juul, and Y.S. Park
- 1635 Aβ-related memory decline in APOE ε4 noncarriers: Implications for Alzheimer disease
Y.Y. Lim, S.M. Laws, V.L. Villemagne, R.H. Pietrzak, T. Porter, D. Ames, C. Fowler, S. Rainey-Smith, P.J. Snyder, R.N. Martins, O. Salvado, P. Bourgeat, C.C. Rowe, C.L. Masters, and P. Maruff

CLINICAL/SCIENTIFIC NOTES

- 1643 Progressive diffuse meningioangiomatosis: Response to bevacizumab treatment
S. Yust-Katz, G. Fuller, S. Fichman-Horn, N. Michaeli, E. Inbar, J. Lukman, D. Limon, I. Steiner, and T. Siegal

CONTINUED

Neurology®

Table of Contents

continued



NEUROIMAGES

- 1645 Multiple cranial nerve palsies due to perineural invasion
A. Chertcoff, N. Morera, F. Pantiu, J.Q. Narváez, F. Vigovich, and R. Reisin
- 1647 Focal photoparoxysmal response in the Heidenhain variant of CJD: Hidden from view!
A.M. Feyissa, E.C. Wirrell, D.T. Jones, N.P. Young, and J.W. Britton

REFLECTIONS: NEUROLOGY AND THE HUMANITIES

- e180 Tremolo
W.A. Horwitz

RESIDENT & FELLOW SECTION

- e182 Mystery Case: Syndrome of bilateral basal ganglia lesions in uremic encephalopathy
C.K. Ahuja, M.K. Yadav, and N. Khandelwal
- e184 Teaching NeuroImages: Biotin-responsive basal ganglia disease
J. Schwarting, R. Lakshmanan, and I. Davagnanam

- e186 Teaching NeuroImages: De novo absence status epilepticus in an adult
P. Datta, O. Hope, and G.P. Kalamangalam

PATIENT PAGE

- e187 Antiseizure medications: Brand name vs generic
S. Karceski

WRITECLICK® EDITOR'S CHOICE

- 1649 Is normosmic Parkinson disease a unique clinical phenotype?
N.I. Bohnen, M.L.T.M. Muller; Author Response: Y.H. Sohn, D.H. Lee
- 1650 Risk of rupture of unruptured cerebral aneurysms in elderly patients
T. Kawada; Author Response: T. Hishikawa, I. Date, S. Tominari, A. Morita

DEPARTMENT

In the Next Issue of *Neurology*®

Podcast at Neurology.org CME Video Patient Page LOE classification LOE recommendation

[Findusnet Facebook](https://www.facebook.com/Findusnet) tinyurl.com/neurologyfan [twitter](https://twitter.com/neurologyfan) twitter.com/GreenJournal



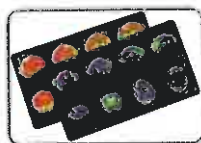

Cover image: FDG-PET demonstrating marked hypometabolism in the bilateral occipital lobes in a patient with Creutzfeldt-Jakob disease. See page 1647.

Look for **Publish Ahead of Print** articles and editorials under the Ahead of Print tab at Neurology.org