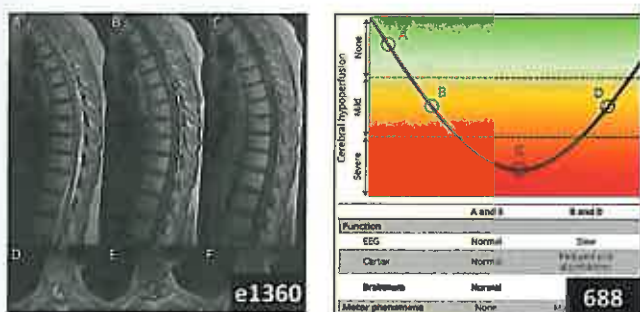
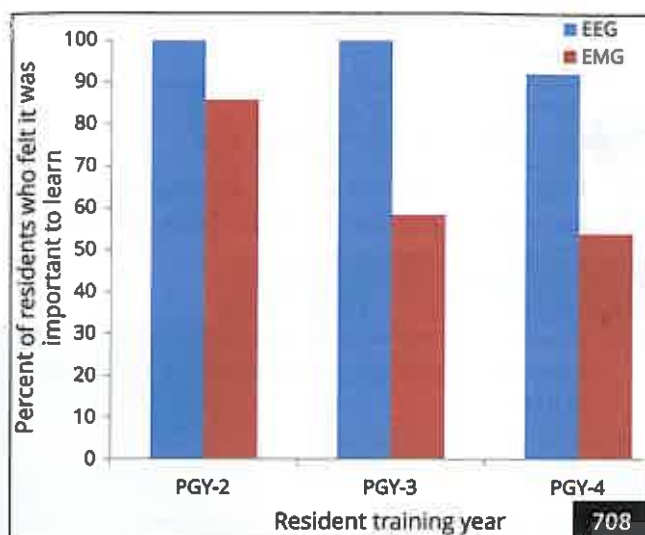




Select figures listed on the Table of Contents only appear within the full-length articles online.

In Focus

- 671 Spotlight on the April 10 issue
- 672 This Week's *Neurology*® Podcast

Editorials

- 673 Are we close to the twilight of IV thrombolysis for acute ischemic stroke patients with large vessel occlusion?
E. Carrera and D. Strbian
- 675 Fitness and dementia risk: Further evidence of the heart-brain connection
N.L. Spartano and T. Ngandu
- 677 The value of including thalamic atrophy as a clinical trial endpoint in multiple sclerosis
M.M. Schoonheim and O. Ciccarelli

Ahead of Print Articles and Editorials

NPub.org/aheadofprint

Articles: Short Format

Full articles at Neurology.org/N

- 679 Comparative safety and efficacy of combined IVT and MT with direct MT in large vessel occlusion
N. Goyal, G. Tsivgoulis, D. Frei, A. Turk, B. Baxter, M.T. Froehler, J. Mocco, A. Pandhi, R. Zand, K. Malhotra, D. Hoit, L. Eljovich, D. Loy, R.D. Turner, J. Mascitelli, K. Espaillet, A.H. Katsanos, A.W. Alexandrov, A.V. Alexandrov, and A.S. Arthur
Editorial, p. 673 Class of Evidence
- 680 Elevated trimethylamine N-oxide related to ischemic brain lesions after carotid artery stenting
C. Wu, C. Li, W. Zhao, N. Xie, F. Yan, Y. Lian, L. Zhou, X. Xu, Y. Liang, L. Wang, M. Ren, S. Li, X. Cheng, L. Zhang, Q. Ma, H. Song, R. Meng, and X. Ji
- 681 Comment: Carotid artery stenting—Is the gut making the decision?
C. Foerch
- 682 Prospective associations between white matter hyperintensities and lower extremity function
S.Y. Moon, P. de Souto Barreto, Y. Rolland, M. Chupin, A. Bouyahia, L. Fillon, J.F. Mangin, S. Andrieu, M. Cesari, and B. Vellas, For the MAPT/DSA Study Group
- 683 Midlife cardiovascular fitness and dementia: A 44-year longitudinal population study in women
H. Hördér, L. Johansson, X. Guo, G. Grimby, S. Kern, S. Östling, and I. Skoog
Editorial, p. 675 Open Access Article
- 684 Age-accelerated cognitive decline in asymptomatic adults with CSF β -amyloid
L.R. Clark, S.E. Berman, D. Norton, R.L. Kosick, E. Jonaitis, K. Blennow, B.B. Bendlin, S. Asthana, S.C. Johnson, H. Zetterberg, and C.M. Carlsson
- 685 Psychiatric comorbidity is associated with disability progression in multiple sclerosis
K.A. McKay, H. Tremlett, J.D. Fisk, T. Zhang, S.B. Patten, L. Kastrukoff, T. Campbell, and R.A. Marrie, For the CIHR Team in the Epidemiology and Impact of Comorbidity on Multiple Sclerosis
CME Course
- 686 Fingolimod effect on gray matter, thalamus, and white matter in patients with multiple sclerosis
L. Gaetano, D.A. Häring, E.-W. Radue, N. Mueller-Lenke, A. Thakur, D. Tomic, L. Kappos, and T. Sprenger
Editorial, p. 677

Continued

687 A multinational study on motor function in early-onset FSHD

J.K. Mah, J. Feng, M.B. Jacobs, T. Duong, K. Carroll, K. de Valle, C.L. Carty, L.P. Morgenroth, M. Guglieri, M.M. Ryan, P.R. Clemens, M. Thangarajh, R. Webster, E. Smith, A.M. Connolly, C.M. McDonald, P. Karachunski, M. Tulinius, A. Harper, A. Cnaan, and Y.-W. Chen, For the Cooperative International Neuromuscular Research Group (CINRG) Investigators

📺 CME Course

688 Differentiating motor phenomena in tilt-induced syncope and convulsive seizures

S. Shmueli, P.R. Bauer, E.W. van Zwet, J.G. van Dijk, and R.D. Thijs

689 The state of clinical research in neurology

D.A. Hall, A.R. Ramos, J.M. Gelfand, A. Videnovic, M. Benatar, C. Cahill, B.M. Kluger, and M. Goldman

What's Happening

690 What's happening in *Neurology**

691 What's happening in *Neurology** Clinical Practice

692 What's happening in *Neurology** Genetics

693 What's happening in *Neurology** Neuroimmunology & Neuroinflammation

694 What's happening in *Without Borders*

G. Birbeck

Views & Reviews

695 Resistance vs resilience to Alzheimer disease: Clarifying terminology for preclinical studies

E.M. Arenaza-Urquijo and P. Vemuri

Reflections: Neurology and the Humanities

704 Inviolable

A. Ginsberg

🔊 Audio

NeuroImages

706 Acute amnesia associated with damaged fiber tracts following anterior fornix infarction

Q.Y. Zhu, H.C. Zhu, and C.R. Song

Resident & Fellow Sections

708 Education Research: The current state of neurophysiology education in selected neurology residency programs

K.M. Daniello and D.J. Weber

e1355 Clinical Reasoning: A 30-year-old man with acute paraplegia and left foot gangrene

V.K. Paliwal, R. Chhirolya, Z. Neyaz, and V. Agarwal

e1360 Teaching NeuroImages: Varicella-zoster virus-related hemorrhagic encephalomyelitis

A. Ganesh, N. Kashani, S.S. Bal, J. Jenkins, and M.M.C. Yeung

e1362 Teaching NeuroImages: A cutaneous vascular malformation hides giant cerebral aneurysms

V. Brunetti, M.A.N. Ferilli, R. Morosetti, and G. Della Marca

Disputes & Debates: Editors' Choice

712 Editors' note: Wrist sensor reveals sympathetic hyperactivity and hypoventilation before probable SUDEP

C. Karam and S. Galetta

712 Reader response: Wrist sensor reveals sympathetic hyperactivity and hypoventilation before probable SUDEP

M. Stewart

713 Author response: Wrist sensor reveals sympathetic hyperactivity and hypoventilation before probable SUDEP

R.W. Picard, M. Migliorini, C. Caborni, F. Onorati, G. Regalla, D. Friedman, and O. Devinsky

713 Editors' note: Mystery Case: A case of fulminant encephalopathy in a 69-year-old woman

C. Karam and S. Galetta

714 Reader response: Mystery Case: A case of fulminant encephalopathy in a 69-year-old woman

A. Ganesh

714 Author response: Mystery Case: A case of fulminant encephalopathy in a 69-year-old woman

G. Lamotte

Department

In the Next Issue of *Neurology**



📺 Cover image

Drawings from video frames during tilt-induced syncope showing differentiating motor phenomena in participants with epilepsy. Colorized by Cindy Abair, *Neurology* Senior Graphics Editor.

See page 688