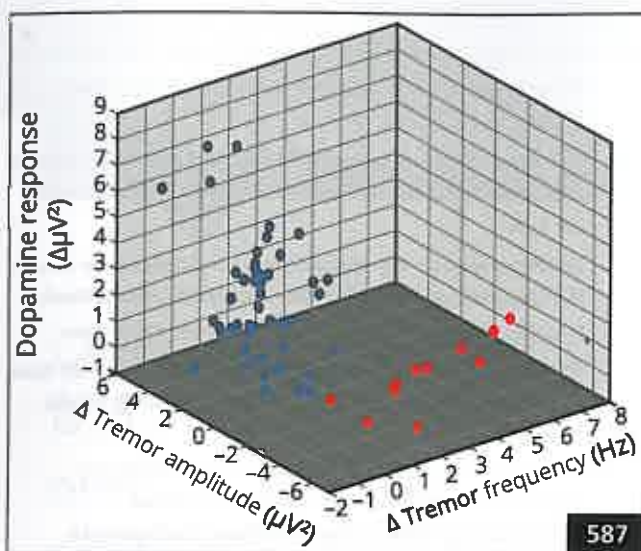
587



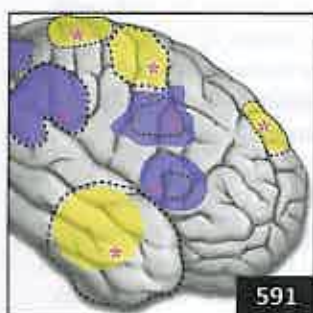

591



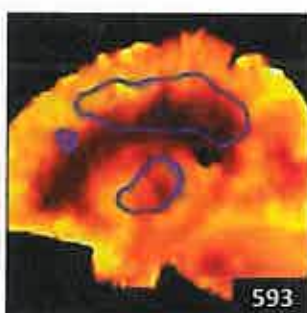

593

Select figures listed on the Table of Contents only appear within the full-length articles online.

## In Focus

579 Spotlight on the March 27 issue

580 This Week's *Neurology*® Podcast

## Editorials

581 No handshake agreement on postural tremor subtypes in Parkinson disease?

A. Hassan

583 Epilepsy and transportation: Moving through the confusion

A. Krumholz and A.T. Berg

585 The promise of noninvasive cerebral hemodynamic assessment in sickle cell anemia

H. Stotesbury, P.W. Hales, and F.J. Kirkham

## Articles: Short Format

Full articles at [Neurology.org/N](http://Neurology.org/N)

587 The nature of postural tremor in Parkinson disease

M.F. Dirks, H. Zach, B.R. Bloem, M. Hallett, and R.C. Helmich

Editorial, p. 581

588 Attention-deficit/hyperactivity disorder medication and seizures

K.K. Wiggs, Z. Chang, P.D. Quinn, K. Hur, R. Gibbons, D. Dunn, I. Brikell, H. Larsson, and B.M. D'Onofrio

CME Course

589 Comment: Has the relationship between ADHD medications and seizures been settled?

J.W. Miller

590 Epilepsy, antiepileptic drugs, and serious transport accidents: A nationwide cohort study

H.E.K. Sundell, Z. Chang, H. Larsson, P. Lichtenstein, C. Almqvist, T. Tomson, and J.F. Ludvigsson

Editorial, p. 583 Patient Page

591 High-frequency oscillations in awake patients undergoing brain tumor-related epilepsy surgery

A.M. Feyissa, G.A. Worrell, W.O. Tatum, D. Mahato, B.H. Brinkmann, S.S. Rosenfeld, K. ReFaey, P.S. Bechtel, and A. Quinones-Hinojosa

592 Association between implementation of a code stroke system and poststroke epilepsy

Z. Chen, L. Churillov, Z. Chen, J. Naylor, M. Koome, B. Yan, and P. Kwan

Class of Evidence

593 Regional oxygen extraction predicts border zone vulnerability to stroke in sickle cell disease

M.E. Fields, K.P. Guilliams, D.K. Ragan, M.M. Binkley, C. Eldenz, Y. Chen, M.L. Hulbert, R.C. McKinstry, J.S. Shlomo, K.D. Vo, A. Doctor, H. An, A.L. Ford, and J.-M. Lee

Editorial, p. 585

594 Comparing intracerebral hemorrhages associated with direct oral anticoagulants or warfarin

R. Kurogi, K. Nishimura, M. Nakai, A. Kada, S. Kamitani, J. Nakagawara, K. Toyoda, K. Ogasawara, J. Ono, Y. Shlokawa, T. Aruga, S. Miyachi, I. Nagata, S. Matsuda, S. Yoshimura, K. Okuchi, A. Suzuki, F. Nakamura, D. Onozuka, K. Ido, A. Kurogi, N. Mukae, A. Nishimura, K. Arimura, T. Kitazono, A. Hagihara, and K. Iihara, J-ASPECT Study Collaborators

Open Access Article

595 Midlife insulin resistance, APOE genotype, and late-life brain amyloid accumulation

L.L. Ekblad, J. Johansson, S. Helln, M. Viitanen, H. Laine, P. Puukka, A. Jula, and J.O. Rinne

CME Course Open Access Article

## Ahead of Print Articles and Editorials

[Npub.org/aheadofprint](http://Npub.org/aheadofprint)

Continued

## 596 Retinal signs and 20-year cognitive decline in the Atherosclerosis Risk in Communities Study

J.A. Deal, A.R. Sharrett, A.M. Rawlings, R.F. Gottesman, K. Bandeen-Roche, M. Albert, D. Knopman, E. Selvin, B.A. Wasserman, B. Klein, and R. Klein

## 597 Moderating effect of APOE $\epsilon 4$ on the relationship between sleep-wake cycle and brain $\beta$ -amyloid

J.Y. Hwang, M.S. Byun, Y.M. Choe, J.H. Lee, D. Yi, J.-W. Choi, S.H. Hwang, Y.J. Lee, and D.Y. Lee, For the KBASE Research Group

## What's Happening

### 598 What's happening in *Neurology*\*

### 599 What's happening in *Neurology*\* Clinical Practice

### 600 What's happening in *Neurology*\* Genetics

### 601 What's happening in *Neurology*\* Neuroimmunology & Neuroinflammation

## Views & Reviews

### 602 Recent advances in head impulse test findings in central vestibular disorders

J.-Y. Chol, H.-J. Kim, and J.-S. Kim

Video

## Clinical/Scientific Notes

### 613 Stem cell injection-induced glioneuronal lesion of the cauda equina

B.S. Lee, R.L. Achey, G.A. Yeane, D.S. Bosler, Z. Aly, D. Ontaneda, J. Morren, and E.C. Benzel

## Reflections: Neurology and the Humanities

### 616 The circus of life

M.V. Vyas

Audio

## NeuroImages

### 618 Dilation lag in Horner syndrome can be measured with a diagnostic imaging system

F. Pellegrini, G. Capello, and R. Napoleone

## Resident & Fellow Section

### 619 Resident & Fellow Rounds

J.J. Millichap and R.E. Strowd III

### e1174 Mystery Case: Tortuous hairs and tortuous blood vessels

I.K. Sharawat, R. Suthar, S. Vyas, A. Rawat, and N. Sankhyan

### 622 Child Neurology: Type 1 sialidosis due to a novel mutation in *NEU1* gene

A. Aravindhan, A. Veerapandiyan, C. Earley, V. Thulas, C. Kresge, and J. Kornitzer

### e1177 Teaching NeuroImages: Sulcal artery syndrome: A hemicord infarct presenting with incomplete Brown-Sequard syndrome

J.M.N. Fong, G.J. Ng, and N.C.K. Tan

### e1179 Teaching Video NeuroImages: Vaguglossopharyngeal neuralgia mimicking a seizure

A.J. Chalissery, M. Gaughan, G. Houghton, G. Mullins, and N. Delanty

Video

## Patient Page

### e1180 Epilepsy, antiepilepsy drugs, and serious car crashes

J. Drazkowski

## Disputes & Debates: Editors' Choice

### 625 Editors' note: Sex-specific stroke incidence over time in the Greater Cincinnati/Northern Kentucky Stroke Study

C. Karam and S. Galetta

### 625 Reader response: Sex-specific stroke incidence over time in the Greater Cincinnati/Northern Kentucky Stroke Study

L.H. Kuller

### 626 Reader response: Sex-specific stroke incidence over time in the Greater Cincinnati/Northern Kentucky Stroke Study

M. Zedde, F.R. Pezzella, Z. Gdovinova, C. Kremer, and V. Caso

### 626 Author response: Sex-specific stroke incidence over time in the Greater Cincinnati/Northern Kentucky Stroke Study

T.E. Madsen, J. Khoury, H. Sucharew, and D. Kleindorfer

### 627 Editors' note: Expression of Concern: Does compensatory hyperparathyroidism predispose to ischemic stroke? Decreased bone mass and increased bone turnover with valproate therapy in adults with epilepsy; An alternative to vitamin D supplementation to prevent fractures in patients with MS; High prevalence of vitamin D deficiency and reduced bone mass in Parkinson's disease

C. Karam and S. Galetta

### 627 Reader response: Expression of Concern: Does compensatory hyperparathyroidism predispose to ischemic stroke? Decreased bone mass and increased bone turnover with valproate therapy in adults with epilepsy; An alternative to vitamin D supplementation to prevent fractures in patients with MS; High prevalence of vitamin D deficiency and reduced bone mass in Parkinson's disease

M.J. Bolland, A. Avenell, G. Gamble, and A. Grey

## Department

### In the Next Issue of *Neurology*\*



### Cover image

Immunohistochemistry of a lesion biopsied from a lumbar nerve root in a patient with induced glioneuronal lesion of the cauda equina. Colorized by Cindy Abair, *Neurology* Senior Graphics Editor.

See page 613