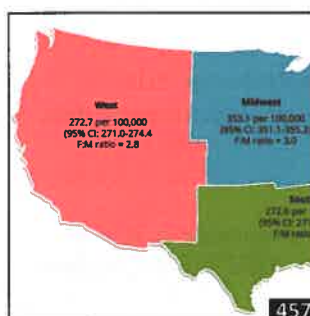
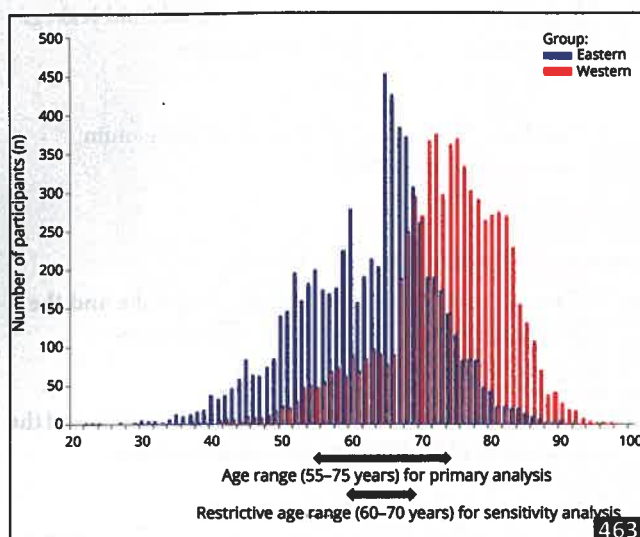




Select figures listed on the Table of Contents only appear within the full-length articles online.

In Focus

- 449 **Spotlight on the March 5 issue**
- 450 **This Week's *Neurology*® Podcast**

Editorials

- 451 **Neurofilament light chain: An important step toward a disease biomarker in multiple sclerosis**
T. Berger and O. Stüve
- 453 **Is outcome of subthalamic nucleus deep brain stimulation in Parkinson disease predictable?**
C.-C. Chen

Articles: Short Format

Full articles at Neurology.org/N

- 455 **Blood neurofilament light chain as a biomarker of MS disease activity and treatment response**
J. Kuhle, H. Kropshofer, D.A. Haering, U. Kundu, R. Meinert, C. Barro, F. Dahlke, D. Tomic, D. Leppert, and L. Kappos
📌 Editorial, p. 451 Open Access Article
- 456 **Validation of an algorithm for identifying MS cases in administrative health claims datasets**
W.J. Culpepper, R.A. Marrie, A. Langer-Gould, M.T. Wallin, J.D. Campbell, L.M. Nelson, W.E. Kaye, L. Wagner, H. Tremlett, L.H. Chen, S. Leung, C. Evans, S. Yao, and N.G. LaRocca, on behalf of the United States Multiple Sclerosis Prevalence Workgroup (MSPWG)
Open Access Article
- 457 **The prevalence of MS in the United States: A population-based estimate using health claims data**
M.T. Wallin, W.J. Culpepper, J.D. Campbell, L.M. Nelson, A. Langer-Gould, R.A. Marrie, G.R. Cutter, W.E. Kaye, L. Wagner, H. Tremlett, S.L. Buka, P. Dilokthornsakul, B. Topol, L.H. Chen, and N.G. LaRocca, on behalf of the US Multiple Sclerosis Prevalence Workgroup
Open Access Article 📌 Podcast
- 458 **Education and cognitive reserve in old age**
R.S. Wilson, L. Yu, M. Lamar, J.A. Schneider, P.A. Boyle, and D.A. Bennett
📌 CME Course
- 459 **Neural correlates of domain-specific cognitive decline: The ARIC-NCS Study**
A.L.C. Schneider, M.L. Senjem, A. Wu, A. Gross, D.S. Knopman, J.L. Gunter, C.G. Schwarz, T.H. Mosley, R.F. Gottesman, A.R. Sharrett, and C.R. Jack, Jr.
- 460 **Relative preservation of facial expression recognition in posterior cortical atrophy**
P.S. Pressman, K. Gola, S.M. Shdo, B.L. Miller, C. Fredericks, C. Mielke, V. Pelak, and K.P. Rankin
- 461 **Charles Bonnet syndrome and periodic alternating nystagmus: Moving visual hallucinations**
N. Minakaran, T. Soorma, A.M. Bronstein, and G.T. Plant
- 462 **Iron deposition in periaqueductal gray matter as a potential biomarker for chronic migraine**
C. Domínguez, A. López, P. Ramos-Cabrera, A. Vieites-Prado, M. Pérez-Mato, C. Villalba, T. Sobrino, X. Rodríguez-Orsorio, F. Campos, J. Castillo, and R. Leira
📌 CME Course

📌 Ahead of Print Articles and Editorials

NPub.org/aheadofprint

Continued

463 Distribution of cerebral microbleeds in the East and West: Individual participant meta-analysis

Y. Yakushiji, D. Wilson, G. Ambler, A. Charidimou, A. Beiser, M.A. van Buchem, C. DeCarli, D. Ding, V. Gudnason, H. Hara, T. Imaizumi, K. Kohara, H.-M. Kwon, L.J. Launer, V. Mok, T. Phan, S.R. Preis, J.R. Romero, S. Seshadri, V. Srikanth, Y. Takashima, Y. Tsushima, Z. Wang, P.A. Wolf, Y. Xiong, S. Yamaguchi, and D.J. Werring

464 Somatosensory system integrity explains differences in treatment response after stroke

M.L. Ingemanson, J.R. Rowe, V. Chan, E.T. Wolbrecht, D.J. Reinkensmeyer, and S.C. Cramer

465 Quality of life predicts outcome of deep brain stimulation in early Parkinson disease

W.M.M. Schuepbach, L. Tonder, A. Schnitzler, P. Krack, J. Rau, A. Hartmann, T.D. Hälbig, F. Pineau, A. Falk, L. Paschen, S. Paschen, J. Volkmann, H.S. Dafsari, M.T. Barbe, G.R. Fink, A. Kühn, A. Kupsch, G.-H. Schneider, E. Seigneuret, V. Fraix, A. Kistner, P.P. Chaynes, F. Ory-Magne, C. Brefel-Courbon, J. Vesper, L. Wojtecki, S. Derrey, D. Maltête, P. Damier, P. Derkinderen, F. Sixel-Döring, C. Trenkwalder, A. Gharabaghi, T. Wächter, D. Weiss, M.O. Pinsker, J.-M. Regis, T. Witjas, S. Thobois, P. Mertens, K. Knudsen, C. Schade-Brittinger, J.-L. Houeto, Y. Agid, M. Vidailhet, L. Timmermann, and G. Deuschl, for the EARLYSTIM study group

➤ Editorial, p. 453 Open Access Article

466 FDG-PET patterns associated with underlying pathology in corticobasal syndrome

M. Pardini, E.D. Huey, S. Spina, W.C. Kreisl, S. Morbelli, E.M. Wassermann, F. Nobili, B. Ghetti, and J. Grafman

What's Happening

467 What's Happening in *Neurology**

468 What's Happening in Innovations in Care Delivery

Views & Reviews

469 A new way to estimate neurologic disease prevalence in the United States: Illustrated with MS

L.M. Nelson, M.T. Wallin, R.A. Marrie, W.J. Culpepper, A. Langer-Gould, J. Campbell, S. Buka, H. Tremlett, G. Cutter, W. Kaye, L. Wagner, and N.G. Larocca, for the United States Multiple Sclerosis Prevalence Workgroup

Open Access

Clinical/Scientific Notes

481 Peripheral neuropathy associated with silver toxicity

E. Naddaf, P.J. Dyck, P.J. Jannetto, D.L. Murray, and P.J.B. Dyck

NeuroImages

484 Acute ischemic stroke due to painless long-segmental aortic dissection

C. Qin and D.-S. Tian

Resident & Fellow Section

486 Clinical Reasoning: A 15-year-old boy with bilateral wrist pain in the setting of weight loss

K.H.V. Lau, W.S. David, and R. Sadjadi

e1136 Clinical Reasoning: A 54-year-old man with dyspnea and muscle weakness

A. Chertcoff, M. Saucedo, L. Bando, F. Pantiu, L. León Cejas, E. Borsini, R. Reisin, and B. Udd

e1141 Teaching NeuroImages: Cerebrospinal fluid leakage observed from skin after acupuncture

S.-M. Noh, K.M. Lee, and B.J. Kim

e1143 Teaching NeuroImages: Migrating sparganum captured on brain MRI

Z. Yan and M. Zheng

Disputes & Debates: Editors' Choice

493 Editors' note: Pattern of polyphenol intake and the long-term risk of dementia in older persons

A. Ganesh and S. Galetta

493 Reader response: Pattern of polyphenol intake and the long-term risk of dementia in older persons

S.R. Brenner

494 Editors' note: Lymphoplasmacyte-rich meningioma involving the whole intracranial dura mater

A. Ganesh and S. Galetta

494 Reader response: Lymphoplasmacyte-rich meningioma involving the whole intracranial dura mater

N. Fukuhara and T. Makifuchi

495 Author response: Lymphoplasmacyte-rich meningioma involving the whole intracranial dura mater

X. Yang and J. Liu

Correction

495 Association of peripheral blood pressure with gray matter volume in 19- to 40-year-old adults

Department

In the Next Issue of *Neurology**



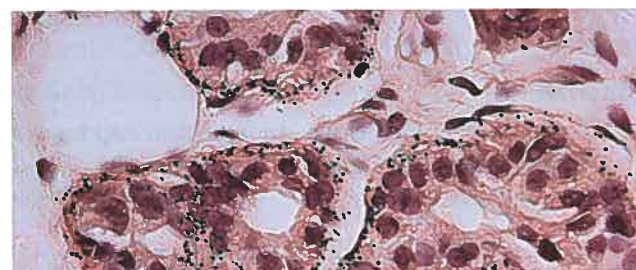

➤ Cover image

Skin biopsy paraffin sections-Congo red stain, demonstrating grayish brown microparticles surrounding sweat glands in a patient with peripheral neuropathy.

See page 481