

ISSUE @ A GLANCE



The challenge of risk stratification in suspected angina, in myocardial infarction without risk factors, and in frail patients

F. Crea

3807

CardioPulse

Gene editing for cardiovascular disease prevention

M. Nicholls

3812

The baby and the bath water: adult cardiac stem cells revisited

B. Nadal-Ginard, E. Cianflone, and D. Torella

3814

The International Lipid Expert Panel (ILEP)—the role of ‘optimal’ collaboration in the effective diagnosis and treatment of lipid disorders

M. Banach

3817

Weekly Journal Scan

A ‘Once-and-Done’ Approach to the Lifelong Reduction of Elevated Cholesterol

F. Paneni and M. Volpe

3820

VIEWPOINT

Ischaemic Heart Disease

Coronary artery disease in the absence of traditional risk factors: a call for action

S.R. Avis, S.T. Vernon, E. Hagström, and G.A. Figtree

3822



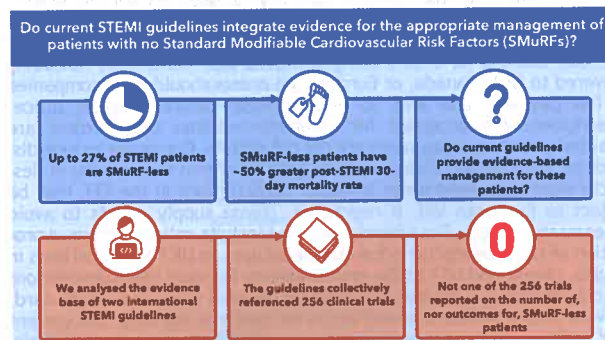

Physical activity and exercise in patients with spontaneous coronary artery dissection and fibromuscular dysplasia

M.S. Tweet, J.W. Olin, A.R. Bonikowske, D. Adlam, and S.N. Hayes

3825

FAST TRACK CLINICAL RESEARCH

Ischaemic Heart Disease

The European bifurcation club Left Main Coronary Stent study: a randomized comparison of stepwise provisional vs. systematic dual stenting strategies (EBC MAIN)

D. Hildick-Smith, M. Egred, A. Banning, P. Brunel, M. Ferenc, T. Hovasse, A. Wlodarczak, M. Pan, T. Schmitz, M. Silvestri, A. Erglis, E. Kretov, J.F. Lassen, A. Chieffo, T. Lefèvre, F. Burzotta, J. Cockburn, O. Darremont, G. Stankovic, M.-C. Morice, and Y. Louvard

3829

Editorial

Left main coronary disease at the bifurcation: should the pendulum swing back towards the provisional stenting approach?

F.A. Jaffer, J. Mehilli, and J. Escaned

3840

CLINICAL RESEARCH

Ischaemic Heart Disease

Fractional flow reserve derived from computed tomography coronary angiography in the assessment and management of stable chest pain: the FORECAST randomized trial

N. Curzen, Z. Nicholas, B. Stuart, S. Wilding, K. Hill, J. Shambrook, Z. Emlinton, D. Ball, C. Barrett, L. Johnson, J. Nuttall, K. Fox, D. Connolly, P. O'Kane, A. Hobson, A. Chauhan, N. Uren, G. McCann, C. Berry, J. Carter, C. Roobottom, M. Mamas, R. Rajani, I. Ford, P. Douglas, and M. Hlatky; on Behalf of the FORECAST Investigators

3844



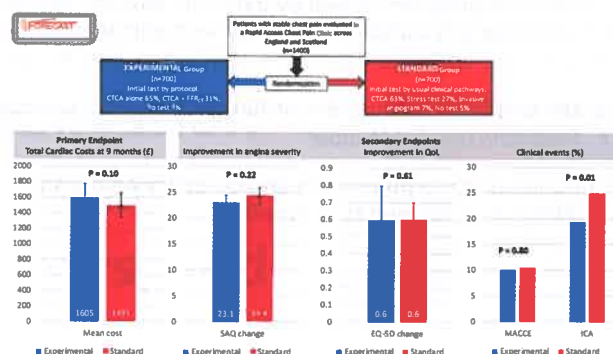

Editorial

Coronary CT angiography as an 'one-stop shop' to detect the high-risk plaque and the vulnerable patient

C. Antoniades and H.W. West

3853

Ischaemic Heart Disease

Frailty and cardiovascular outcomes in the National Health and Aging Trends Study

A.A. Damluji, S.-E. Chung, Q.-L. Xue, R.K. Hasan, M. Moscucci, D.E. Forman, K. Bandeen-Roche, W. Batchelor, J.D. Walston, J.R. Resar, and G. Gerstenblith

3856

Editorial

Moving beyond chronological age: frailty as an important risk factor for cardiovascular disease

A.R. Orkaby

3866

Ischaemic Heart Disease

Prognostic value of stress echocardiography assessed by the ABCDE protocol

Q. Ciampi, A. Zagatina, L. Cortigiani, K. Wierzbowska-Drabik, J.D. Kasprzak, M. Haberka, A. Djordjevic-Dikic, B. Beleslin, A. Boshchenko, T. Ryabova, N. Gaibazzi, F. Rigo, C. Dodi, I. Simova, M. Samardjiev, A. Barbieri, D. Morrone, V. Lorenzoni, C. Prota, B. Villari, F. Antonini-Canterin, M. Pepi, C. Carpegiani, P.A. Pellikka, and E. Picano; on behalf of the Stress Echo 2020 Study Group of the Italian Society of Echocardiography and Cardiovascular Imaging (SIECVI)

3869

Editorial

Stress echocardiography: the quest for risk stratification beyond myocardial ischaemia

R. Senior and R. Khattar

3879

DISCUSSION FORUM

In the pool: dilution or drowning?

V. Dayan, N. Freemantle, F. Barili, P. Myers, and D. Taggart

3882

When a meta-analysis equals a single large-scale trial with meaningful follow-up

E.P. Navarese, D.J. Kereiakes, D.A. Gorog, A.J. Lansky, and F. Andreotti

3884

CARDIOVASCULAR FLASHLIGHT

Coronary compression caused by extrinsic adventitial damage: case of an early complication of trans-catheter tricuspid annuloplasty with cardioband device

F.M. Lauri, C. Fernández-Golfín, J.L. Zamorano, and A. Sanchez-Recalde

3886

Infected emphysematous pericardial effusion with tamponade

N.A. Devanand and T.P. Webber

3887

Simultaneous acute pulmonary and coronary embolism

S.-W. Meng, T.-Y. Ko, and M.-Y. Hsieh

3888



Open Access Paper



For the podcast associated with this article, please visit <https://academic.oup.com/eurheartj/pages/Podcasts>



Visit EHJ's mobile site
<https://academic.oup.com/eurheartj>



www.eurheartj.com