BRAIN

A JOURNAL OF NEUROLOGY



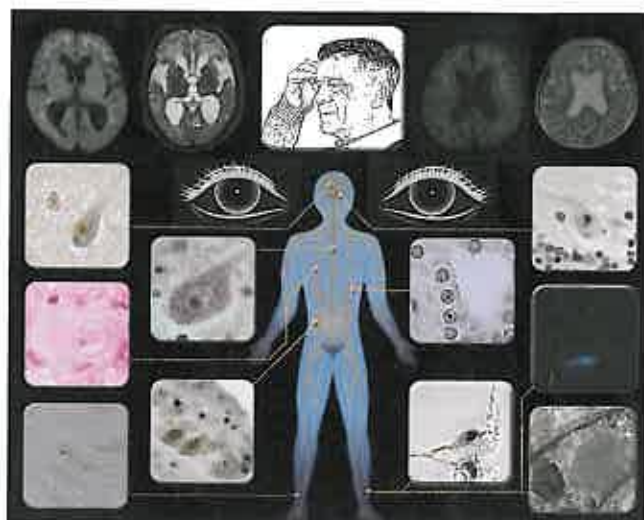

Cover image: Clinical and histopathological features of adult onset neuronal intranuclear inclusion disease (NIID), which often presents with dementia, miosis, bladder dysfunction and peripheral neuropathy. From Sone et al. Clinicopathological features of adult-onset neuronal intranuclear inclusion disease. Pp. 3170–3186.

©Highwaystarz/Fotolia, ©Artemida-psy/Shutterstock, ©Sebos/Shutterstock.

Contents

Editorial

D. M. Kullmann
3051

Scientific Commentaries

Interleukin-4 induced I (IL4I1) promotes central nervous system remyelination

S. Pluchino and L. Peruzzotti-Jametti
3052

Default mode network, connectivity, traumatic brain injury and post-traumatic amnesia

E. D. Bigler
3054

What is the role of TDP-43 in C9orf72-related amyotrophic lateral sclerosis and frontotemporal dementia?

J. Scaber and K. Talbot
3057

Presymptomatic anterior frontal involvement in corticobasal degeneration

C. Kobylecki and D. M. Mann
3059

Review Article

Brain networks under attack: robustness properties and the impact of lesions

H. Aerts, W. Fias, K. Caeyenberghs and D. Marinazzo
3063

Report

Self-induced intracerebral gamma oscillations in the human cortex

J. Corlier, D. Rimsky-Robert, M. Valderrama, K. Lehongre, C. Adam, S. Clémenceau, S. Charpier, J. Bastin, P. Kahane, J.-P. Lachaux, V. Navarro and M. Le Van Quyen
3084

Original Articles

Prevention of vincristine-induced peripheral neuropathy by genetic deletion of SARM1 in mice

S. Geisler, R. A. Doan, A. Strickland, X. Huang, J. Milbrandt and A. DiAntonio

3092

Pathogenic variants in KCTD7 perturb neuronal K⁺ fluxes and glutamine transport

M. N. Moen, R. Fjær, E. H. Hamdani, J. K. Laerdahl, R. J. Menchini, M. D. Vigeland, Y. Sheng, D. E. Undlien, B. Hassel, M. A. Salih, H. Y. El Khashab, K. K. Selmer and F. A. Chaudhry

3109

IL411 augments CNS remyelination and axonal protection by modulating T cell driven inflammation

K. Psachoulia, K. A. Chamberlain, D. Heo, S. E. Davis, J. D. Paskus, S. E. Nanesco, J. L. Dupree, T. A. Wynn and J. K. Huang

3121

Disconnection between the default mode network and medial temporal lobes in post-traumatic amnesia

S. De Simoni, P. J. Grover, P. O. Jenkins, L. Honeyfield, R. A. Quest, E. Ross, G. Scott, M. H. Wilson, P. Majewska, A. D. Waldman, M. C. Patel and D. J. Sharp

3137

Microbleed and microinfarct detection in amyloid angiopathy: a high-resolution MRI-histopathology study

S. J. van Veluw, A. Charidimou, A. J. van der Kouwe, A. Lauer, Y. D. Reijmer, I. Costantino, M. E. Gurol, G. J. Biessels, M. P. Frosch, A. Viswanathan and S. M. Greenberg

3151

Genome-wide association study in essential tremor identifies three new loci

S. H. Müller, S. L. Girard, F. Hopfner, N. D. Merner, C. V. Bourassa, D. Lorenz, L. N. Clark, L. Tittmann, A. I. Soto-Ortolaza, S. Klebe, M. Hallett, S. A. Schneider, C. A. Hodgkinson, W. Lieb, Z. K. Wszolek, M. Pendziwiat, O. Lorenzo-Betancor, W. Poewe, S. Ortega-Cubero, K. Seppi, A. Rajput, A. Hussl, A. H. Rajput, D. Berg, P. A. Dion, I. Wurster, J. M. Shulman, K. Srulijes, D. Haubenberger, P. Pastor, C. Vilariño-Güell, R. B. Postuma, G. Bernard, K.-H. Ladwig, N. Dupré, J. Jankovic, K. Strauch, M. Panisset, J. Winkelmann, C. M. Testa, E. Reischl, K. E. Zeuner, O. A. Ross, T. Arzberger, S. Chouinard, G. Deuschl, E. D. Louis, G. Kuhlenbäumer and G. A. Rouleau

3163

Clinicopathological features of adult-onset neuronal intranuclear inclusion disease

J. Sone, K. Mori, T. Inagaki, R. Katsumata, S. Takagi, S. Yokoi, K. Araki, T. Kato, T. Nakamura, H. Koike, H. Takashima, A. Hashiguchi, Y. Kohno, T. Kurashige, M. Kuriyama, Y. Takiyama, M. Tsuchiya, N. Kitagawa, M. Kawamoto, H. Yoshimura, Y. Suto, H. Nakayasu, N. Uehara, H. Sugiyama, M. Takahashi, N. Kokubun, T. Konno, M. Katsuno, F. Tanaka, Y. Iwasaki, M. Yoshida and G. Sobue

3170

Exosome secretion is a key pathway for clearance of pathological TDP-43

Y. Iguchi, L. Eid, M. Parent, G. Soucy, C. Bareil, Y. Riku, K. Kawai, S. Takagi, M. Yoshida, M. Katsuno, G. Sobue and J.-P. Julien

3187

Timing and significance of pathological features in C9orf72 expansion-associated frontotemporal dementia

S. C. Vatsavayi, S. J. Yoon, R. C. Gardner, T. F. Gendron, J. N. S. Vargas, A. Trujillo, M. Pribadi, J. J. Phillips, S. E. Gaus, J. D. Hixson, P. A. Garcia, G. D. Rabinovici, G. Coppola, D. H. Geschwind, L. Petrucelli, B. L. Miller and W. W. Seeley

3202

A de novo compound targeting α -synuclein improves deficits in models of Parkinson's disease

W. Wrasidlo, I. F. Tsigelny, D. L. Price, G. Dutta, E. Rockenstein, T. C. Schwarz, K. Ledolter, D. Bonhaus, A. Paulino, S. Eleuteri, Å. A. Skjerveik, V. L. Kouznetsova, B. Spencer, P. Desplats, T. Gonzalez-Ruelas, M. Trejo-Morales, C. R. Overk, S. Winter, C. Zhu, M.-F. Chesselet, D. Meier, H. Moessler, R. Konrat and E. Masliah

3217

Astroglial pathology predominates the earliest stage of corticobasal degeneration pathology

H. Ling, G. G. Kovacs, J. P. G. Vonsattel, K. Davey, K. Y. Mok, J. Hardy, H. R. Morris, T. T. Warner, J. L. Holton and T. Revesz

3237

Whole-brain analysis reveals increased neuroanatomical asymmetries in dementia for hippocampus and amygdala

C. Wachinger, D. H. Salat, M. Weiner and M. Reuter for the Alzheimer's Disease Neuroimaging Initiative

3253

Neuro-cognitive mechanisms of simultanagnosia in patients with posterior cortical atrophy

J. Neitzel, M. Ortner, M. Haupt, P. Redel, T. Grimmer, I. Yakushev, A. Drzezga, P. Bublak, C. Preul, C. Sorg and K. Finke

3267

Neurophysiological mechanisms of cortical plasticity impairments in schizophrenia and modulation by the NMDA receptor agonist D-serine

J. T. Kantrowitz, M. L. Epstein, O. Beggel, S. Rohrig, J. M. Lehrfeld, N. Revheim, N. P. Lehrfeld, J. Reep, E. Parker, G. Silipo, M. Ahissar and D. C. Javitt

3281

Medial reward and lateral non-reward orbitofrontal cortex circuits change in opposite directions in depression

W. Cheng, E. T. Rolls, J. Qiu, W. Liu, Y. Tang, C.-C. Huang, X. Wang, J. Zhang, W. Lin, L. Zheng, J. Pu, S.-J. Tsai, A. C. Yang, C.-P. Lin, F. Wang, P. Xie and J. Feng

3296

Dorsal column

Grey Matter

'Perfect mind': on Shakespeare and the brain

R. McCrum

3310

John Walton, Lord Walton of Detchant: a man of influence and goodwill

A. Compston

3314

Letters to the Editor

Glial mitochondriopathy in infantile neuroaxonal dystrophy: pathophysiological and therapeutic implications

M. A. Farrar, H. L. Teoh, S. Brammah, T. Roscioli and M. Cardamone

e67

Reply: Glial mitochondriopathy in infantile neuroaxonal dystrophy: pathophysiological and therapeutic implications

K. J. Kinghorn, J. I. Castillo-Quan, L. Li, K. P. Bhatia, A. Y. Abramov, J. Hardy and L. Partridge

e68

The next step for imaging the subthalamic nucleus

B. U. Forstmann, M. C. Keuken and A. Alkemade

e69

MORC2 mutation causes severe spinal muscular atrophy-phenotype, cerebellar atrophy, and diaphragmatic paralysis

G. Schottmann, C. Wagner, F. Seifert, W. Stenzel and M. Schuelke

e70

Erratum

e71

