BRAIN



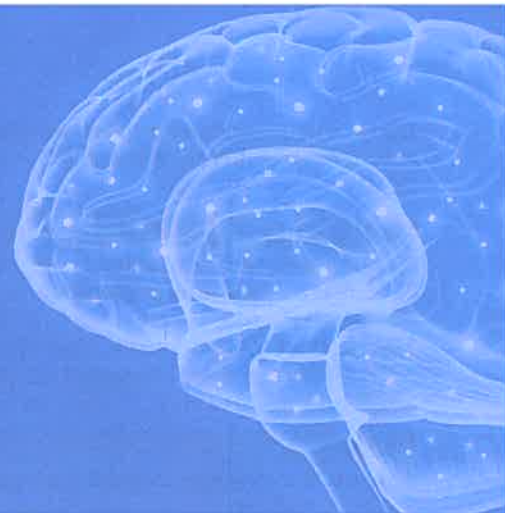

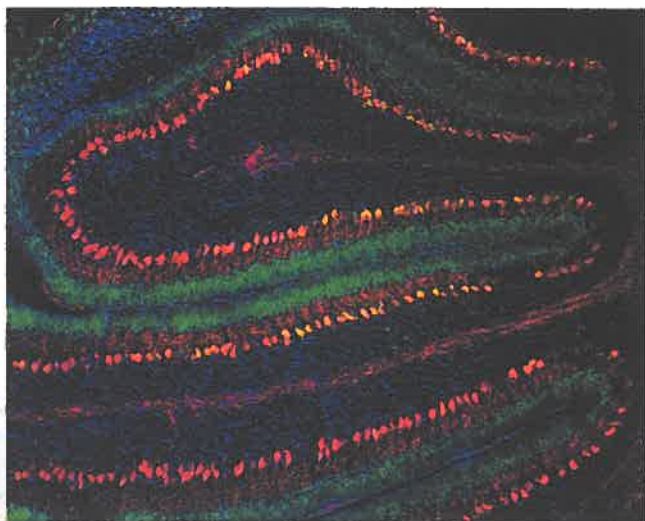

Cover image: Immunohistochemical detection of RNF220 in the cerebellum of an 8-day-old mouse. From Sferra *et al.* Biallelic mutations in RNF220 cause laminopathies featuring leukodystrophy, ataxia and deafness. Pp. 3020–3035.

Contents

Editorial

Call for emergency action to limit global temperature increases, restore biodiversity and protect health

L. Atwoli, A. H. Baqui, T. Benfield, R. Bosurgi, F. Godlee, S. Hancock, R. Horton, L. Laybourn-Langton, C. A. Monteiro, I. Norman, K. Patrick, N. Praities, M. G. M. Olde Rikkert, E. J. Rubin, P. Sahni, R. Smith, N. Talley, S. Turale and D. Vázquez
2897

Essay

From a different angle: 50 years of cerebral computed tomography

B. Lutters and P. J. Koehler
2900

Scientific Commentaries

An unexpected iron in the fire of speech production

M. Sommer, S. SheikhBahaei and G. A. Maguire
2904

Cellular correlates of epileptic spikes with high-frequency oscillations in the human temporal lobe

G. Huberfeld and M. Le Van Quyen
2906

The yin and yang of intracellular reactive oxygen species following T-cell activation

H. S. Mousa and J. L. Jones
2909

Distal symmetric polyneuropathy in diabetes: a progressive disorder?

T. S. Jensen and N. B. Finnerup
2912

Review Articles

Karyopherin abnormalities in neurodegenerative proteinopathies

T. Pasha, A. Zatorska, D. Sharipov, B. Rogelj, T. Hortobágyi and F. Hirth
2915

Macrophage phagocytosis after spinal cord injury: when friends become foes

J. Van Broeckhoven, D. Sommer, D. Dooley, S. Hendrix and A. J. P. M. Franssen
2933

Updates

Beyond the average patient: how neuroimaging models can address heterogeneity in dementia

S. Verdi, A. F. Marquand, J. M. Schott and J. H. Cole
2946

The potential of serum neurofilament as biomarker for multiple sclerosis

S. Bittner, J. Oh, E. K. Havrdová, M. Tintoré and F. Zipp
2954

Reports

Plasma amyloid- β ratios in autosomal dominant Alzheimer's disease: the influence of genotype

A. O'Connor, J. Pannee, T. Poole, C. Arber, E. Portelius, I. J. Swift, A. J. Heslegrave, E. Abel, N. Willumsen, H. Rice, P. S. J. Weston, N. S. Ryan, J. M. Polke, J. M. Nicholas, S. Mead, S. Wray, L. Chávez-Gutiérrez, C. Frost, K. Blennow, H. Zetterberg and N. C. Fox
2964

PTEN somatic mutations contribute to spectrum of cerebral overgrowth

D. C. Koboldt, K. E. Miller, A. R. Miller, J. M. Bush, S. McGrath, K. Leraas, E. Crist, S. Fair, W. Schwind, S. Wijeratne, J. Fitch, J. Leonard, A. Shaikhouni, M. E. Hester, V. Magrini, M.-L. Ho, C. R. Pierson, R. K. Wilson, A. P. Ostendorf, E. R. Mardis and T.A. Bedrosian
2971

Elevated iron concentration in putamen and cortical speech motor network in developmental stuttering

G. J. Cler, S. Krishnan, D. Papp, C. E. E. Wiltshire, J. Chesters and K. E. Watkins
2979

Gys1 antisense therapy rescues neuropathological bases of murine Lafora disease

S. Ahonen, S. Nitschke, T. R. Grossman, H. Kordasiewicz, P. Wang, X. Zhao, D. R. Guisso, S. Kasiri, F. Nitschke and B.A. Minassian
2985

Clinical Trial

Motor cortex stimulation for chronic neuropathic pain: results of a double-blind randomized study

C. Hamani, E. T. Fonoff, D. C. Parravano, V. A. Silva, R. Galhardoni, B. A. Monaco, J. Navarro, L. T. Yeng, M. J. Teixeira and D.C. de Andrade
2994

Original Articles

Engineered microRNA-based regulatory element permits safe high-dose miniMECP2 gene therapy in Rett mice

S. E. Sinnott, E. Boyle, C. Lyons and S. J. Gray
3005

Biallelic mutations in RNF220 cause laminopathies featuring leukodystrophy, ataxia and deafness

A. Sferra, P. Fortugno, M. Motta, C. Aiello, S. Petrini, A. Cioffi, F. Cipressa, I. Moroni, V. Leuzzi, L. Pieroni, F. Marini, O. Boespflug Tanguy, E. Eymard-Pierre, F. R. Danti, C. Compagnucci, G. Zambruno, A. Brusco, F. M. Santorelli, L. Chiapparini, P. Francalanci, A. L. Loizzo, M. Tartaglia, G. Cestra and E. Bertini
3020

Biallelic variants in VPS50 cause a neurodevelopmental disorder with neonatal cholestasis

P. E. Schneeberger, S. Nampoothiri, T. Holling, D. Yesodharan, M. Alawi, A. S. Knisely, T. Müller, B. Plecko, A. R. Janecke and K. Kutsche
3036

UNC13B variants associated with partial epilepsy with favourable outcome

J. Wang, J.-D. Qiao, X.-R. Liu, D.-T. Liu, Y.-H. Chen, Y. Wu, Y. Sun, J. Yu, R.-N. Ren, Z. Mei, Y.-X. Liu, Y.-W. Shi, M. Jiang, S.-M. Lin, N. He, B. Li, W.-J. Bian, B.-M. Li, Y.-H. Yi, T. Su, H.-K. Liu, W.-Y. Gu and W.-P. Liao for the China Epilepsy Gene 1.0 Project
3050

Neuronal deletion of Wwox, associated with WOREE syndrome, causes epilepsy and myelin defects

S. Repudi, D. J. Steinberg, N. Elazar, V. L. Breton, M. S. Aquilino, A. Saleem, S. Abu-Swai, A. Vainshtein, Y. Eshed-Eisenbach, B. Vijayaragavan, O. Behar, J. J. Hanna, E. Peles, P. L. Carlen and R. I. Aqeilan
3061

Interictal spikes with and without high-frequency oscillation have different single-neuron correlates

T. A. Guth, L. Kunz, A. Brandt, M. Dümpelmann, K. A. Klotz, P. C. Reinacher, A. Schulze-Bonhage, J. Jacobs and J. Schönberger
3078

Lesion location and lesion creation affect outcomes after focused ultrasound thalamotomy

D. J. Segar, A. M. Lak, S. Lee, M. Harary, V. Chavakula, P. Lauro, N. McDannold, J. White and G. R. Cosgrove
3089

Huntingtin silencing delays onset and slows progression of Huntington's disease: a biomarker study

H. Liu, C. Zhang, J. Xu, J. Jin, L. Cheng, X. Miao, Q. Wu, Z. Wei, P. Liu, H. Lu, P. C. M. van Zijl, C. A. Ross, J. Hua and W. Duan
3101

The spatiotemporal changes in dopamine, neuromelanin and iron characterizing Parkinson's disease

E. Biondetti, M. D. Santin, R. Valabrègue, G. Mangone, R. Gaurav, N. Pyatigorskaya, M. Hutchison, L. Yahia-Cherif, N. Villain, M.-O. Habert, I. Arnulf, S. Leu-Semenescu, P. Dodet, M. Vila, J.-C. Corvol, M. Vidailhet and S. Lehericy
3114

Dimethyl fumarate treatment restrains the antioxidative capacity of T cells to control autoimmunity

M. Liebmann, L. Korn, C. Janoschka, S. Albrecht, S. Lauks, A. M. Herrmann, A. Schulte-Mecklenbeck, N. Schwab, T. Schneider-Hohendorf, M. Eveslage, B. Wildemann, F. Luessi, S. Schmidt, M. Diebold, S. Bittner, C. C. Gross, S. Kovac, F. Zipp, T. Derfuss, T. Kuhlmann, S. König, S. G. Meuth, H. Wiendl and L. Klotz
3126

Human platelet lysate biotherapy for traumatic brain injury: preclinical assessment

O. Nebie, K. Carvalho, L. Barro, L. Delila, E. Faivre, T.-Y. Renn, M.-L. Chou, Y.-W. Wu, A. Nyam-Erdene, S.-Y. Chou, L. Buée, C.-J. Hu, C.-W. Peng, D. Devos, D. Blum and T. Burnouf
3142

Predicting neurological recovery after traumatic spinal cord injury by time-resolved analysis of monocyte subsets

R. A. Heller, J. Seelig, H. L. Crowell, M. Pilz, P. Haubruck, Q. Sun, L. Schomburg, V. Daniel, A. Moghaddam and B. Biglari
3159

SREBP2 gene therapy targeting striatal astrocytes ameliorates Huntington's disease phenotypes

G. Birolini, G. Verlengia, F. Talpo, C. Maniezzi, L. Zentilin, M. Giacca, P. Conforti, C. Cordiglieri, C. Caccia, V. Leoni, F. Taroni, G. Biella, M. Simonato, E. Cattaneo and M. Valenza
3175

Effects of statins on dopamine loss and prognosis in Parkinson's disease

S. Ho Jeong, H. S. Lee, S. J. Chung, H. S. Yoo, J. H. Jung, K. Baik, Y. H. Lee, Y. H. Sohn and P. H. Lee
3191

Sex modifies APOE ε4 dose effect on brain tau deposition in cognitively impaired individuals

S. Yan, C. Zheng, M. D. Paranjpe, Y. Li, W. Li, X. Wang, T. L. S. Benzinger, J. Lu and Y. Zhou for the Alzheimer's Disease Neuroimaging Initiative
3201

Dementia with Lewy bodies: association of Alzheimer pathology with functional connectivity networks

J. Schumacher, J. L. Gunter, S. A. Przybelski, D. T. Jones, J. Graff-Radford, R. Savica, C. G. Schwarz, M. L. Senjem, C. R. Jack Jr, V. J. Lowe, D. S. Knopman, J. A. Fields, W. K. Kremers, R. C. Petersen, N. R. Graff-Radford, T. J. Ferman, B. F. Boeve, A. J. Thomas, J.-P. Taylor and K. Kantarci
3212

Pharmacological SARM1 inhibition protects axon structure and function in paclitaxel-induced peripheral neuropathy

T. Bosanac, R. O. Hughes, T. Engber, R. Devraj, A. Brearley, K. Danker, K. Young, J. Kopatz, M. Hermann, A. Berthemy, S. Boyce, J. Bentley and R. Krauss
3226

Giant axonal neuropathy: cross-sectional analysis of a large natural history cohort

D. X. Bharucha-Goebel, G. Norato, D. Saade, E. Paredes, V. Biancavilla, S. Donkervoort, R. Kaur, T. Lehky, M. Fink, D. Armao, S. J. Gray, M. Waite, S. Debs, G. Averion, Y. Hu, W. M. Zein, A. R. Foley, M. Jain and C. G. Bönnemann
3239

Progression and regression of nerve fibre pathology and dysfunction early in diabetes over 5 years

D. Ziegler, G. J. Bönhof, A. Strom, K. Straßburger, Y. Karusheva, J. Szendroedi and M. Roden for the GDS group
3251

Pathological laughter and crying: insights from lesion network-symptom-mapping

J. Klingbeil, M. Wawrzyniak, A. Stockert, M.-L. Brandt, H.-R. Schneider, M. Metelmann and D. Saur
3264

Letter to the Editor

Expanding the mutational landscape and clinical phenotype of the YIF1B related brain disorder

E. Medico Salsench, R. Maroofian, R. Deng, K. Lanko, A. Nikoncuk, B. Pérez, O. Sánchez-Lijarcio, S. Ibáñez-Mico, A. Wojcik, M. Vargas, N. Abbas Al-Sannaa, M. Y. Girgis, T. R. D. Silveira, P. Bauer, A. Schroeder, C.-T. Fong, A. Begtrup, M. Babaei, M. B. Toosi, F. Ashrafzadeh, S. Imannezhad, M. Doosti, N. Ahangari, P. Najarzadeh Torbati, E. Ghayoor Karimiani, D. Murphy, E. Cali, I. H. Kaya, M. AlMuhaizea, D. Colak, K. J. Cardona-Londoño, S. T. Arold, H. Houlden, A. Bertoli-Avella, N. Kaya and T. S. Barakat
e85

Erratum

e86

