

In Focus

- 303 Spotlight on the February 13 issue
- 304 This Week's *Neurology*® Podcast

Editorials

- 305 Comparing nasogastric and direct tube feeding in stroke: Enteral feeding going down the tube
M. Galovic
- 307 Does cigarette smoking do nothing but harm?
S. Fujioka, R.-M. Wu, and Y. Tsuboi
- 309 Defining response profiles after alemtuzumab: Rare paradoxical disease exacerbation
H. Wendl, P.A. Calabresi, and S.G. Meuth

Articles: Short Format

Full articles at Neurology.org/N

- 312 **Outcomes among patients with direct enteral vs nasogastric tube placement after acute stroke**
R.A. Joundi, G. Saposnik, R. Martino, J. Fang, J. Porter, and M.K. Kapral
📌 Editorial, p. 305
- 313 **Long-term cardiovascular prognosis after transient ischemic attack: Associated predictors**
A. Ois, A. Zabalza, A. Moreira, E. Cuadrado-Godla, J. Jimenez-Conde, E. Giral-Steinhauer, A. Rodríguez-Campello, C. Soriano-Tarraga, and J. Roquer
📌 CME Course
- 314 **Onabotulinum toxin-A injections for sleep bruxism: A double-blind, placebo-controlled study**
W.G. Ondo, J.H. Simmons, M.H. Shahid, V. Hashem, C. Hunter, and J. Jankovic
📌 Class of Evidence
- 315 **Randomized, double-blind, placebo-controlled trial of arimocloamol in rapidly progressive SOD1 ALS**
M. Benatar, J. Wu, P.M. Andersen, N. Atassi, W. David, M. Cudkowicz, and D. Schoenfeld
Open Access Article 📌 Class of Evidence
- 316 **Clinical spectrum of hemiplegic migraine and chances of finding a pathogenic mutation**
N. Pelzer, J. Haan, A.H. Stam, L.S. Vijfhuizen, S.C. Koelwijn, A. Smagge, B. de Vries, M.D. Ferrari, A.M.J.M. van den Maagdenberg, and G.M. Terwindt
- 317 **Smoking and Parkinson disease: Evidence for gene-by-smoking interactions**
P.-C. Lee, I. Ahmed, M.-A. Lorient, C. Mulot, K.C. Paul, J.M. Bronstein, B. Ritz, and A. Elbaz
📌 Editorial, p. 307
- 318 **Smoking affects the interferon beta treatment response in multiple sclerosis**
E.R. Petersen, A.B. Otural, N. Koch-Henriksen, M. Magyarl, P.S. Sørensen, F. Sellebjerg, and H.B. Søndergaard
- 319 **Activation of disease during therapy with alemtuzumab in 3 patients with multiple sclerosis**
T. Wehrum, L.-A. Beume, O. Stich, I. Mader, M. Mäurer, A. Czaplinski, C. Weller, and S. Rauer
📌 Editorial, p. 309

📌 Ahead of Print Articles and Editorials

NPub.org/aheadofprint

Continued

- 320 **Auditory brainstem function in microcephaly related to Zika virus infection**
D. Marques Abramov, T. Saad, S.-C. Gomes-Junior, D. de Souza e Silva, I. Araújo, M.E. Lopes Morelra, and V.V. Lazarev

- 321 **Hearing impairment in patients with myotonic dystrophy type 2**
J. van Vliet, A.A. Tieleman, B.G.M. van Engelen, G. Bassez, L. Servals, A. Béhin, T. Stojkovic, J. Meulstee, J.A.M. Engel, G. Lamas, B. Eymard, W.I.M. Verhagen, and E. Marnelle
CME Course

What's Happening

- 322 **What's happening in *Neurology****
- 323 **What's happening in *Neurology** *Clinical Practice***
- 324 **What's happening in *Neurology** *Genetics***
- 325 **What's happening in *Neurology** *Neuroimmunology & Neuroinflammation***

Contemporary Issues: Innovations in Education

- 326 **Entrustable professional activities: A useful concept for neurology education**
H. Horak, R. Englander, D. Barratt, J. Kraakevik, M. Soni, and E. Tiriyaki, On behalf of the UES subcommittee of the AAN

Clinical/Scientific Notes

- 333 **Infantile-onset hand dystonia with intellectual disability: Clues to *ARX* mutations**
D.P. Breen, S. Mercimek-Andrews, and A.E. Lang
Video

Reflections: Neurology and the Humanities

- e623 **Simply call him abuelo**
T.D. McKinley
Audio

NeuroImages

- 336 **Hemorrhagic encephalitis associated with H3N2 influenza A viral pneumonia**
M.A. AbdelRazek, M. Leone, and N. Venna

Resident & Fellow Section

- e625 **Clinical Reasoning: Siblings with progressive weakness, hypotonia, nystagmus, and hearing loss**
K.K. Set, A.R.B. Weber, F.J. Serajee, and A.M. Huq
- e632 **Education Research: Physician identification and patient satisfaction on an academic neurology inpatient service**
C.R. Leon Guerrero, T. Anderson, and A.R. Zazulla

- 338 **Journal Club: Relationship between carotid arterial properties and cerebral white matter hyperintensities**
J.W. Squair, T.S. Field, and A.A. Phillips

- e637 **Teaching NeuroImages: Cerebrotendinous xanthomatosis: A rare treatable adult-onset lipid storage disease**
M.S. Makary, Y.Y. Kisanuki, N.N. Arln, and H.W. Slone

Disputes & Debates: Editors' Choice

- 341 **Editors' note: Activity limitations and subjective well-being after stroke**
C. Karam and R.C. Griggs
- 341 **Reader response: Activity limitations and subjective well-being after stroke**
A. Ganesh
- 342 **Author response: Activity limitations and subjective well-being after stroke**
D.B. Zahuranec, L.E. Skolarus, and J.F. Burke
- 342 **Editors' note: Odor identification as a biomarker of preclinical AD in older adults at risk**
C. Karam and R.C. Griggs
- 343 **Reader response: Odor identification as a biomarker of preclinical AD in older adults at risk**
N.I. Bohnen and M. Muller
- 343 **Author response: Odor identification as a biomarker of preclinical AD in older adults at risk**
M.-E. Lafaille-Magnan and J.C.S. Breitner

Department

In the Next Issue of *Neurology**



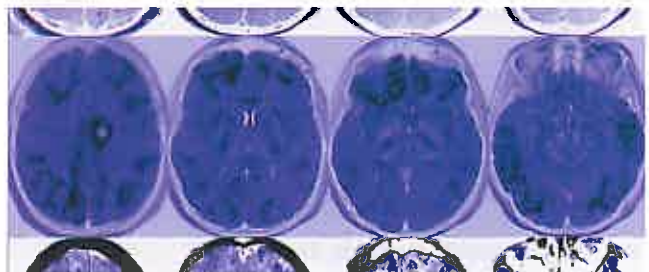

Cover image

T2 fluid-attenuated inversion recovery (FLAIR) sequence MRI showing widespread subcortical hemorrhage in a patient with H3N2 influenza-A viral pneumonia. Colored by Cindy Abair, *Neurology* senior graphics editor. See page 336